LETTER TO THE EDITOR

Open Access

Algorithmic approach in the diagnosis of pediatric uveitis



Farhad Salehzadeh 1*0

Uveitis is defined as an intraocular inflammation involving the iris, ciliary body, or choroid [1]. Uveitis is caused by disorders of diverse etiologies including wide spectrum of infectious and non-infectious causes. These entities can be categorized into three groups based on their etiologies: infectious, non-infectious, and masquerade syndrome [2].

"Infectious uveitis" including viruses, bacteria, fungi, parasites, and mycobacteria, may directly infect intraocular tissues or trigger host immune response that led to ocular inflammation.

"Non-infectious uveitis" refers to uveitis resulting from immune-mediated inflammation, which may be associated with autoimmune diseases or may be a solitary ocular disease. Trauma of the eyeball, intraocular procedures, or medications may also induce uveitis [1, 2].

Masquerade syndrome refers to lymphoma, intraocular foreign body, retinal detachment, or other causes that may mimic intraocular inflammation; it should always be considered and ruled out before making the diagnosis [3].

Uveitis in the pediatric differs from adult uveitis in that it is commonly asymptomatic but can become chronic and cause damage to ocular structures. The diagnosis may be delayed for many reasons, including the difficulties in communicating with and examining young children. Uveitis morbidities in pediatric patients include cataract, glaucoma, and amblyopia [4].

The International Uveitis Study Group (IUSG) and Standardization of Uveitis Nomenclature (SUN) criteria allow ophthalmologists to classify uveitis for research

*Correspondence:
Farhad Salehzadeh
salehzadeh_f@yahoo.com

¹Pediatric Department, Bouali Children's Hospital, Ardabil University of
Medical Sciences (ARUMS), Ardabil, Iran

and clinical purposes. The SUN criteria divide uveitis into anterior uveitis (iris and the anterior ciliary body), intermediate uveitis (posterior ciliary body and vitreous), posterior uveitis (retina and/or choroid), and panuveitis (all structures affected) [5].

According to the (SUN) criteria, regarding timing, uveitis is classified as acute (duration of less than 6 weeks), recurrent (repeated episodes of uveitis separated by periods of inactivity≥3 months in duration without treatment), and chronic (persistent uveitis characterized by relapse in less than 3 months after discontinuation of therapy [4].

Most cases of pediatric uveitis are non-infectious (67.2–93.8%) [6]. Most studies report JIA as the main underlying systemic disease associated with childhood non-infectious uveitis [6].

Toxoplasmosis is the most common form of infectious uveitis in most studies [7]., Toxocariasis is the second infectious cause of uveitis [4]. In Europe, poststreptococcal uveitis accounts for 2.5–10.6% of pediatric cases [3].

Etiological diagnosis of uveitis begins with the first step of taking history followed by systemic and ocular examination, subsequently there is a long list of differential diagnosis to rule out or rule in the possible etiology. With lack of algorithmic approach laboratory investigation has its own challenging, and other subspecialty consultation may be required.

The present figure (Fig. 1) defines a practical algorithmic approach in diagnosis of pediatric uveitis. Algorithms solve problem by showing the step-by-step evaluation. Steps in building of this algorithm include the following criterion: location as anterior or posterior or intermediate, and unilateral or bilateral findings and the course of disease as an acute, or chronic involvements. If patients have anterior uveitis, then characteristic features



© The Author(s) 2024. **Open Access** This article is licensed under a Creative Commons Attribution 4.0 International License, which permits use, sharing, adaptation, distribution and reproduction in any medium or format, as long as you give appropriate credit to the original author(s) and the source, provide a link to the Creative Commons licence, and indicate if changes were made. The images or other third party material in this article are included in the article's Creative Commons licence, unless indicated otherwise in a credit line to the material. If material is not included in the article's Creative Commons licence and your intended use is not permitted by statutory regulation or exceeds the permitted use, you will need to obtain permission directly from the copyright holder. To view a copy of this licence, visit http://creativecommons.org/licenses/by/4.0/. The Creative Commons Public Domain Dedication waiver (http://creativecommons.org/publicdomain/zero/1.0/) applies to the data made available in this article, unless otherwise stated in a credit line to the data.

Salehzadeh Pediatric Rheumatology (2024) 22:26 Page 2 of 3

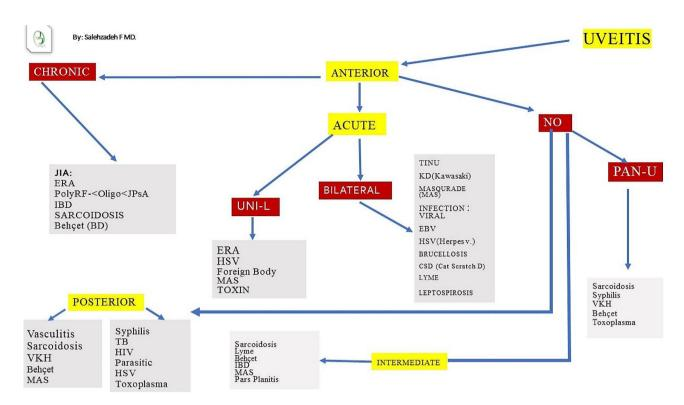

Fig. 1 Algorithmic approach in the diagnosis of pediatric uveitis. VKH: Vogt Kayanagi Harada TINU: Tubulointerstitial Nephritis and Uveitis Syndrome MAS: masquerade CSA: Cat scratch disease KD: Kawasaki Disease TB: tuberculosis JIA: Juvenile Idiopathic arthritis BD: Behçet disease IBD: Inflammatory bowel disease ERA: Enthesitis-related arthritis HSV: herpes simplex virus JPsA: juvenile psoriatic arthritis

as chronic or acute form, alongside with single or both eyes involvement help to focus some limited causes. Same approaches are in chronic or intermediate and posterior uveitis.

Although this algorithm may lack some uncommon diseases, PRSI (Pediatric Rheumatology Society of Iran) proposed this algorithmic approach for stepwise diagnostic manner in pediatric uveitis.

Abbreviations

VKH Vogt Kayanagi Harada

TINU Tubulointerstitial Nephritis and Uveitis Syndrome

MAS Masquerade

CSA Cat scratch disease

KD Kawasaki Disease

TB Tuberculosis

JIA Juvenile Idiopathic arthritis

BD Beh?et disease

IBD Inflammatory bowel disease ERA Enthesitis-related arthritis

HSV Herpes simplex virus JPsA Juvenile psoriatic arthritis

IUSG International Uveitis Study Group

SUN Standardization of Uveitis Nomenclature

Acknowledgements

None.

Author contributions

FS carried out this algorithmic approach to diagnosis of pediatric uveitis.

Funding

There is not any funding in this study.

Data availability

please contact author (Salehzadeh F.) for all data requests.

Declarations

Ethics approval and consent to participate

This article does not contain any studies with human participants or animals performed by any of the authors.

Consent for publication

Not applicable.

Competing interests

The authors declare that they have no competing interests.

Received: 30 December 2023 / Accepted: 26 January 2024 Published online: 14 February 2024

References

- Jabs DA, Nussenblatt RB, Rosenbaum JT. Standardization of uveitis nomenclature working G. Standardization of uveitis nomenclature for reporting clinical data. Results of the first international workshop. Am J Ophthalmol. 2005;140(3):509e16.
- Deschenes J, Murray PI, Rao NA, Nussenblatt RB, International Uveitis Study G. International Uveitis study group (IUSG): clinical classification of uveitis. Ocul Immunol Inflamm. 2008;16(1):1e2.
- Maleki A, Anesi SD, Look-Why S, Manhapra A, Foster CS. Pediatric uveitis: a comprehensive review. Surv Ophthalmol. 2022;67(2):510–29. https://doi. org/10.1016/j.survophthal.2021.06.006. Epub 2021 Jun 25. PMID: 34181974.
- LaMattina KC, Koreishi AF. What is new in paediatric uveitis? Curr Opin Ophthalmol. 2018;29(5):412–18. https://doi.org/10.1097/ICU.00000000000000000501.).
- Deschenes J, Murray PI, Rao NA, Nussenblatt RB. International Uveitis study group. International uveitis study group (IUSG): clinical

- classification of uveitis. Ocul Immunol Inflamm. 2008;16(1):1–2. https://doi.org/10.1080/09273940801899822.
- Curragh DS, O'Neill M, McAvoy CE, Rooney M, McLoone E. Pediatric uveitis in a well-defined population: improved outcomes with immunosuppressive therapy. Ocul Immunol Inflamm. 2018;26(6):978–85. https://doi.org/10.1080/ 09273948.2017.1305420.).
- Rahimi M, Oustad M, Ashrafi A. Demographic and clinical features of pediatric uveitis at a tertiary referral center in Iran. Middle East Afr J Ophthalmol. 2016;23(3):237–40. https://doi.org/10.4103/0974-9233.186096.

Publisher's Note

Springer Nature remains neutral with regard to jurisdictional claims in published maps and institutional affiliations.