RESEARCH ARTICLE

Clinical characteristics and risk factors of coronary artery lesions in chinese pediatric Takayasu arteritis patients: a retrospective study

Yingjie Xu^{1,2}, Lingfeng Luo⁴, Gaixiu Su², Jia Zhu², Min Kang², Dan Zhang², Jianming Lai^{2*} and Xiaohui Li^{1,3*}

Abstract

Backgroud To summarize the clinical characteristics and identify the risk factors for pediatric Takayasu arteritis (TAK) with coronary artery lesions (CALs).

Methods Clinical data of pediatric TAK patients in our center were retrospectively assessed. Independent risk factors for CALs were identified using multivariate logistic regression analysis. Survival analysis was used to compare differences in survival rates between the groups.

Results Among the 66 pediatric TAK cases, the incidence of accompanying CALs was 39.4%. In the CAL group, 19 (73.1%) cases started within 36 months. None of the patients had symptoms of angina or ischemia on electrocardiogram (ECG), the CALs were detected using coronary ultrasound. The CALs most commonly were the left main and right coronary arteries. The lesions were mostly small or middle coronary artery aneurysms; some children may have giant coronary aneurysmal dilations, thrombosis and heart failure. The age of onset and symptom onset to diagnosis in TAK patients with CAL were lower than those in TAK patients without CAL(P < 0.005). TAK patients with CAL had significantly higher CRP,WBC, PLT,TNF- α and IL-2R levels (P < 0.05), lower HGB (P = 0.01), lower rate of renal artery stenosis (RAS) (P = 0.009). In multivariate logistic regression, the risk factors for pediatric TAK combined with CAL included the age of TAK onset (OR = 0.9835, 95% CI: 0.9710–0.9946, P = 0.006) and RAS (OR = 0.1901, 95% CI: 0.0386–0.7503, P = 0.03). In addition, there was no significant difference in survival rates between the two groups after regular treatment.

Conclusion This study showed that the occurrence of CAL in pediatric TAK patients has a relatively more rapid clinical course, and a stronger inflammatory state at the time of diagnosis. The earlier the age of TAK onset and without RAS are more likely to cause CAL.

Keywords Takayasu arteritis, Pediatric, Coronary involvement, Risk factors, Coronary aneurysmal dilation

²Department of Rheumatology, Capital Institute of Pediatrics, Beijing, China

³Department of Cardiology, Capital Institute of Pediatrics, Beijing, China ⁴Department of Occupational and Environmental Health, School of Public Health, Suzhou Medical College, Soochow University, Suzhou, China

© The Author(s) 2023. **Open Access** This article is licensed under a Creative Commons Attribution 4.0 International License, which permits use, sharing, adaptation, distribution and reproduction in any medium or format, as long as you give appropriate credit to the original author(s) and the source, provide a link to the Creative Commons licence, and indicate if changes were made. The images or other third party material in this article are included in the article's Creative Commons licence, unless indicated otherwise in a credit line to the material. If material is not included in the article's Creative Commons licence, unless indicated by statutory regulation or exceeds the permitted use, you will need to obtain permission directly from the copyright holder. To view a copy of this licence, visit http://creativecommons.org/licenses/by/4.0/. The Creative Commons Public Domain Dedication waiver (http://creativecommons.org/publicdomain/zero/1.0/) applies to the data made available in this article, unless otherwise stated in a credit line to the data.

*Correspondence: Jianming Lai laijm99@sina.com Xiaohui Li Ixhmaggie@126.com ¹Capital Institute of Pediatrics-Peking University Teaching Hospital, Beijing, China





Backgroud

Takayasu arteritis (TAK) refers to full-thickness arterial inflammation involving the aorta and its main branches that leads to arterial lumen stenosis or occlusion [1]. TAK complicated by coronary artery lesions (CAL) leads to myocardial infarction (MI), which causes TAK-associated death [2-4]. Although TAK is more common in adult females than in children and infants^[5.6], recent studies have reported that pediatric patients with TAK may have CALs ^[7.8]. Wilson et al. [9] presented three adolescent females with TAK and MI who underwent balloon angioplasty, three-vessel coronary artery bypass grafting, and cardiac transplantation. When complicated by coronary abnormalities, the prognosis is generally poor because of the non-specificity of clinical manifestations with delayed diagnosis and difficulty of treatment. Therefore, it is important to further study and determine the clinical characteristics and risk factors of pediatric TAK complicated by CAL, and identify high-risk groups and provide effective intervention measures early to improve their prognosis.

It has been reported ^[10.11] that adults with TAK complicated with CALs were primarily related to the age of onset, disease duration, and atherosclerosis-related factors such as triglyceride (TG) and high-density lipoprotein cholesterol (HDL-C) levels. A recent study [12] compared the clinical characteristics of nine pediatric and 29 adult TAK patients with CAL. Children with TAK and CALs had higher disease activity than their adult counterparts on the first positive coronary assessment. The incidence of coronary aneurysmal dilation was higher in the pediatric group. To the best of our knowledge, this is the largest sample size study on the evaluation of CALs and the associated risk factors in pediatric TAK patients. However, the mean age at diagnosis of pediatric TA patients was 14.3 years old, which did not include children of all ages. The early research of our center found that children with TAK, especially infants and young children, have many blood vessels involved, severe systemic symptoms, poor prognosis, and some children have growth and development restrictions. In addition, infants and young children with TAK cannot express symptoms of hypertension such as dizziness and headache, so they are more likely to be misdiagnosed $^{[13.14]}$. In addition, it is possible that some of the underlying pathogenic mechanisms in pediatric TAK are different from those in adults [15–17]. Therefore, data for adults or adolescents cannot represent all pediatric TAK patients.

Thus, we conducted this study to summarize and analyze the clinical characteristics and risk factors of pediatric TAK combined with CAL, including infants, and to provide an evidence-based basis for the early screening of high-risk children with TAK.

Materials and methods

This study was conducted in accordance with the Declaration of Helsinki and approved by the ethics committee of the Capital Institute of Pediatrics.

Patients. This retrospective cohort study included all pediatric patients with TAK who were admitted to the Children's Hospital affiliated with the Capital Institute of Pediatrics between January 2009 and December 2021. A case search was initially conducted in the hospital information system using the International Classification of Diseases, 10th version code for TAK (M31.4). Two independent reviewers confirmed the diagnosis of TAK, and patients with other types of vasculitis, including Kawasaki disease (KD), were excluded. Pediatric TAK was diagnosed in patients with disease onset ≤ 18 years of age who met the European League Against Rheumatism (EULAR)/ Pediatric Rheumatology International Trials Organization (PRINTO)/ Pediatric Rheumatology European Society (PReS) classification criteria for TAK [18]. Patients with incomplete information or without coronary ultrasound evaluation at the time of diagnosis were excluded. According to CAL, the patients were divided into two groups: pediatric TAK patients with CAL (CAL group) and pediatric TAK patients without CAL (non-CAL group). The definition of CAL includes [19] coronary artery stenosis, obstruction, tumor-like expansion, fistula, and other lesions. Coronary artery dilatation was used to calculate the Z-value of the coronary artery based on sex, age, weight, and echocardiographic records, and was classified as: (1) No coronary artery dilation (<2.0); (2) Coronary artery dilation $(2.0 \sim 2.5)$; (3) Small coronary artery aneurysm (2.5 < 5.0); (4) Middle coronary artery aneurysm (5.0~< 10.0) and the absolute value of inner diameter < 8.0 mm; (5) Large and/or giant coronary aneurysms (≥ 10.0) or absolute diameter ≥ 8.0 mm. Except for non-dilated coronary arteries, these are collectively referred to as CALs. (Fig. 1)

Data collection. The data included demographics, history, disease course, signs and symptoms, clinical classification, disease activity, laboratory tests, angiographic results, follow-up time, and outcomes. The disease duration was calculated from the first clinical manifestation that could be recalled and confirmed. Clinical classification of TAK based on the location of Lupi-Herrea vascular lesions, it can be divided into (1) brachiocephalic artery type involving the aortic arch and branches; (2) thoracoabdominal aortic type, involving the thoracic aorta, abdominal aorta, and branches; (3) extensive type, which has the clinical characteristics of both abovementioned types; and (4) pulmonary artery type, involving the pulmonary artery and any systemic artery. The disease activity criteria were adopted from the disease activity index proposed by Kerr et al. [20]. The score includes: (1) systemic symptoms, such as fever

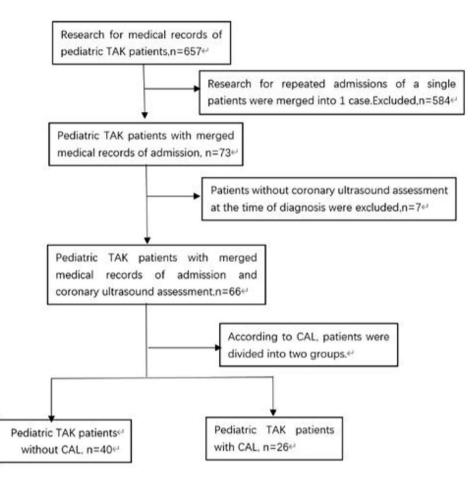

Fig. 1 Consort flow diagram

and skeletal muscle symptoms; (2) average erythrocyte sedimentation rate (AESR) increased rapidly; (3) vascular ischemia or inflammation, such as intermittent claudication, weakened or no pulse, vascular murmur andpain, and asymmetric blood pressure; (4) abnormal angiography. A score ≥ 2 points indicated disease activity. Laboratory tests included white blood cells (WBC), hemoglobin (HGB), platelet count (PLT), C-reactive protein (CRP), AESR, ferritin (FS), tumor necrosis factor-alpha (TNF- α), interleukin-6 (IL-6), IL-2 receptor (IL-2R), IL-8, total cholesterol, low-density lipoprotein cholesterol (LDL-C), HDL-C, TG, and immune function. Angiographic results included coronary, vascular B-flow, and intracranial Doppler ultrasonography, magnetic resonance angiography (MRA), and arterial computed tomography (CT). Arterial hypertension was defined as in-office blood pressure (systolic and/or diastolic)≥95th percentile for individuals with matched age, sex, and height, as suggested in the guidelines [21.22].

Statistical analysis. All data were entered into Epi-Data and statistically analyzed using SPSS software (version 20.0; IBM SPSS Inc., Chicago, USA). Continuous variables are expressed as mean±standard deviation

(mean±SD) or median (interquartile range), and classified variables are expressed as frequencies and percentages [n (%)]. The chi-square test was used to compare groups of classified variables, and the skewness kurtosis test was used to determine whether continuous variables were normally distributed. An independent sample t-test was used to compare groups that met the normal distribution, and the nonparametric rank-sum test was used to compare groups with non-normal distribution. A multivariable logistic regression analysis was performed to identify risk factors associated with TAK, using variables with a significant intergroup difference (p < 0.05) between pediatric patients with and without CAL. Survival analysis was used to compare the difference in survival rates between groups. All tests were performed using a twosided, and the level of statistical significance was set at P<0.05.

Results

Clinical characteristics and coronary artery involvement in the CAL group (Table 1)

Sixty-six pediatric TAK patients were selected. There were 26 (39.4%) cases in the CAL group; 19 (73.1%) cases

Table 1 C	omparison o	of demographic, clinica	I characteristics, and lab	poratory findings betwee	n CAL group and non-CAI	_ group

	Total N=66	CAL group N=26	non-CAL group N=40	P values
Age of onset, months	85.2 (12.0-133.8)	12.0 [3.1–48.7]	115.6[82.1–146.0]	< 0.001
Gender				
female, n (%)	43 (65.2)	18 (61.2)	25 (62.5)	0.77
Symptom onset to diagnosis, day	20.0 (8.0-31.5)	11.5 [7.0–20.0]	28.0 [14.8-60.0]	0.01
Clinical manifestation, n (%)				
Fever	38 (57.6)	18 (69.2)	20 (50.0)	0.20
No pulse/weak pulse	18 (27.3)	7 (26.9)	11 (27.5)	1.00
Hypertension	30 (45.5)	8 (30.8)	22 (55.0)	0.09
Malaise	10 (15.2)	2 (7.7)	8 (20.0)	0.31
vascular murmur	14 (21.2)	4 (15.4)	10 (25.0)	0.53
Laboratory findings				
CRP, mg/L	41.5 [3.8-105.3]	64.5 [22.2-139.8]	25.0 [3.2-82.5]	0.04
AESR, mm/h	46.0 [12.5-89.5]	47.5 [18.2-86.0]	41.5 [11.8–95.0]	0.78
WBC, 10^9/L	10.3 [7.8–16.5]	13.9 [9.9–18.8]	8.7 [7.3–12.1]	0.002
HGB, g/L	106.7±21.3	99.4±19.8	111.4±21.1	0.02
PLT, 10^9/L	401.0 [278.3-512.8]	481.5 [310.8-596.5]	346.5 [253.2-428.8]	0.01
FIB, g/L(2–4)	11.0 [9.0-17.7]	3.5[3.0-4.7]	4.9[2.9-4.6]	0.95
Na, mmol/L(135–145)	8.5 [4.7–20.0]	139.0[136.0-140.8]	139.9[136.0-141.0]	0.95
Albumin, g/l(35–55)	408.5 [341.5–659.0]	37.1[32.5-41.1]	39.5[36.0-43.1]	0.11
TNF-a, pg/mL	27.0 [15.0–37.0]	14.4 [10.6–18.6]	10.0 [7.9–16.0]	0.01
IL-6, pg/mL	157.0 [89.0-292.3]	12.1 [6.1–26.0]	7.7 [4.4–15.8]	0.06
IL-2R, pg/mL	3.0 [3.0–3.0]	527.0 [365.5-1547.2]	380.0 [292.2-566.5]	0.03
IL-8, pg/mL	27.0 [15.0–37.0]	26.0 [15.0–37.0]	27.5 [15.8–40.5]	0.71
FS, ng/mL	157.0 [89.0-292.3]	195.5 [94.0-385.5]	123.0 [87.2-238.2]	0.16
NIH score,(mean ± SD)	3.0 [3.0–3.0]	3.0 [2.0–3.0]	3.0 [3.0-3.0]	0.29
Numano classification, n (%)				0.60
1	24(36.4)	11 (42.3)	13 (32.5)	
2	9(13.6)	4 (15.4)	5 (12.5)	
3	33(50.0)	11 (42.3)	22 (55.0)	
4	0	0	0	
Carotid artery stenosis(CAS), n (%)	8 (12.1)	3 (11.5)	5 (12.5)	1.00
Aorticinsufficiency, n (%)	1(1.5)	0 (0.0)	1 (2.5)	1.00
Aortectasia, n (%)	1(1.5)	0 (0.0)	1 (2.5)	1.00
Thoracic aortic stenosis (TAS), n (%)	9 (13.6)	3 (11.5)	6 (15.0)	0.97
Abdominal aortic stenosis (AAS), n (%)	9 (13.6)	2 (7.7)	7 (17.5)	0.44
Renal artery stenosis (RAS), n (%)	24 (36.4)	4 (15.4)	20 (50.0)	0.009
Renal hypoperfusion, n (%)	6 (9.1)	1 (3.8)	5 (12.5)	0.45

CRP, C-reactive protein; AESR, average erythrocyte sedimentation rate; WBC, white blood cell; HGB, hemoglobin; PLT, platelet; FIB, fibrinogen; TNF-α, tumor necrosis factor-alpha; IL-6, interleukin-6; IL-2R, interleukin-2 receptor; IL-8, interleukin-8; FS, ferritin; NIH, National Institutes of Health

started within 36 months, of which two (7.7%) started at one month. Eighteen (69.2%) patients had a fever, eight (30.8%) had hypertension, and eight (30.8%) had rash. 12 (46.2%) patients were misdiagnosed with atypical KD due to CAL. These patients were under three years of age and did not meet the diagnosis of typical KD. Among them, nine children received intravenous immunoglobulin (IVIG) and oral high-dose aspirin (ASP), but the inflammatory reaction was not controlled. The temperature of the three patients was normal after IVIG combined with oral prednisone (PRE), but fever recurred when PRE was stopped. None of the patients had symptoms of angina or ischemia on electrocardiogram (ECG), the CALs were detected using coronary ultrasound. They were all dilated, without stenosis, occlusion and fistula. The most frequently affected coronary arteries were left main coronary artery (LMCA), right coronary artery (RCA), and left circumflex artery (CX), with the affected rates of 84.6%, 73.1%, 65.4% respectively. The rate of single, two, three and four vessel disease were 30.8%, 34.6%, 3.8% and 30.7% respectively. The median Z values of LMCA, LAD, CX and RCA were 5.3[3.1–6.5], 3.6[3.2–5.2], 3.0[2.8–3.8], 5.2[2.8–6.6] respectively, indicating that most CALs were

small or middle coronary artery aneurysms. Five giant coronary aneurysmal dilations were formed with a maximum Z-value of 15.37. One case showed beaded changes, and two patients showed mural thrombosis (Fig. 2). Cardiac findings showed heart failure, pericardial effusion, and pulmonary hypertension in four, one, and two patients, respectively.

All 26 patients were treated with corticosteroids precombined with infliximab (IFX) and methotrexate (MTX), tocilizumab (TCZ) and MTX, and cyclophosphamide (CP) in 17 (65.4%), two (7.7%), and five (19.2%) cases, respectively. All the patients received ASP and/ or warfarin as anticoagulant therapy. Four patients were administered anti-heart failure treatment simultaneously, and two patients received bosentan orally to reduce pulmonary artery pressure. The median follow-up time was four years, and 24 patients were stable. Nine patients with coronary artery dilatation recovered in >1 year, and 14 regressed in more than 0.5 years. None of the patients developed MI or angina. Two patients died of irregular treatment during follow-up.

Comparison of clinical characteristics and laboratory findings between pediatric TAK patients with and without CAL

Differences in clinical characteristics and laboratory findings between pediatric TAK patients with and without CAL are listed in Table 1. The age of onset and symptom onset to diagnosis in TAK patients with CAL were lower than those in TAK patients without CAL (P < 0.05). Laboratory findings showed that TAK patients with CAL had significantly higher CRP,WBC, PLT,TNF- α ,

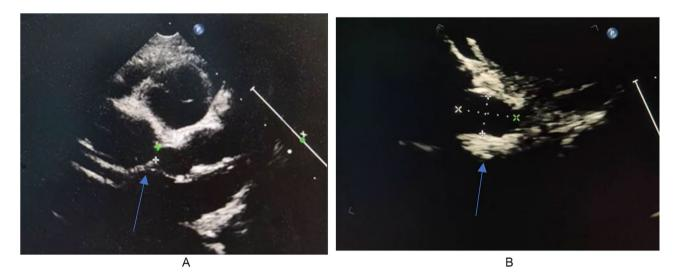

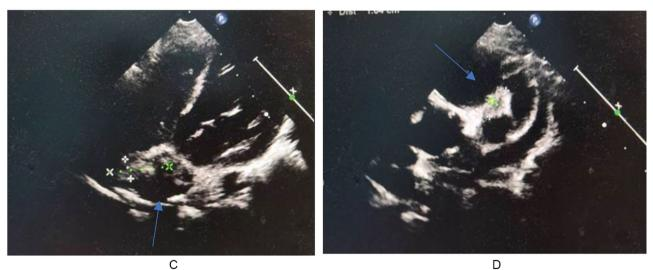

Fig. 2 A Ultrasound showed aneurysmal dilation of the left main coronary artery in Patient(P) 8 (arrow). B Ultrasound showed aneurysmal dilation of the left main coronary artery in P9 (arrow). C Ultrasound showed right coronary artery thrombosis in P8 (arrow) D Ultrasound showed thrombosis in the left anterior descending coronary artery in P8 (arrow)

 Table 2
 Multivariate regression analysis of risk factors associated

 with coronary artery disease in pediatric TAK

	SE	χ2	OR	95% CI	P values
Age of onset	0.0060	7.7030	0.9835	0.9710– 0.9946	0.006
Symptom onset to diagnosis	0.0043	0.0147	0.9995	0.9851- 1.0060	0.90
WBC	0.0670	1.9210	1.0973	0.9681– 1.2624	0.17
TNF-a	0.0164	0.0471	1.0036	0.9683– 1.0384	0.83
RAS	0.7428	4.9950	0.1901	0.0386– 0.7503	0.03

S.E., Standard error; $\chi 2$, chi-square test; OR, odds ratio; Cl, confidence interval; WBC, white blood cell; TNF-a, tumor necrosis factor-alpha; RAS, renal artery stenosis

and IL-2R levels than those in other patients (P<0.05); HGB was significantly lower in patients with CAL than in other patients (P<0.05). Among patients without CAL, the number of patients with renal artery stenosis (RAS) was significantly higher than that in the CAL group (P=0.009). However, no statistical differences were found in the clinical manifestations, NIH score, disease activity, sex, fibrinogen (FIB), sodium (Na), and albumin. None of the patients had a history of smoking, drinking, diabetes, or a family history of hereditary hypercholesterolemia or hypertriglyceridemia. Serum total cholesterol, LDL-C, HDL-C, and TG levels were within normal ranges.

The risk factors of pediatric TAK involving the coronary artery

We selected WBC, which showed the most significant difference between pediatric TAK with and without CAL, to represent the various inflammatory markers in the model. The final variables included in the multivariate logistic regression model were age of onset, symptom onset to diagnosis, WBC, TNF-a, and RAS. In multivariate logistic regression, the risk factors for pediatric TAK combined with CAL included the age of TAK onset (OR=0.9835, 95%CI: 0.9710–0.9946, P=0.006), and RAS (OR=0.1901, 95%CI: 0.0386–0.7503, P=0.03) (Table 2).

Survival analysis of CAL and non-CAL groups

After treatment, there was no statistically significant difference in the survival rate between the CAL and non-CAL groups (P > 0.05) (Fig. 3).

Discussion

TAK is a chronic, nonspecific, large- and medium-sized vascular inflammatory disease that mainly affects the aorta and its branches. The coronary artery is an important medium-sized vessel in the heart that may also be involved. Once the lesion is aggravated, thrombosis can develop, leading to MI and even death [23–25]. Even if immediate ischemia does not occur because of coronary artery occlusion, vessels that have been inflamed in systemic vasculitides, such as TAK, show premature atherosclerosis, placing patients at risk for MI [27]. TAK combined with CALs directly affects prognosis ^[28.29].

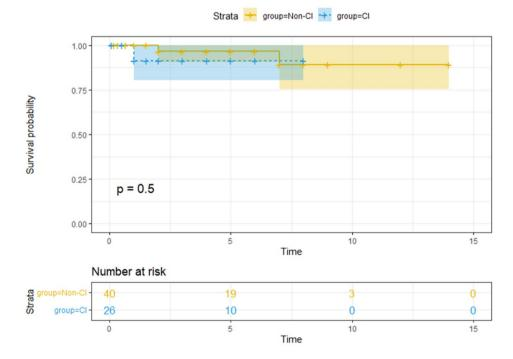

Fig. 3 Survival rate analysis of CAL and non-CAL groups after treatment

Therefore, it is of great significance to screen the risk factors for CAL in TAK patients, and to take appropriate prevention and control measures to improve their prognosis.

Previous studies [30.31] reported that the incidence of adult TAK combined with CAL varies greatly (3-30%), and the incidence in pediatric TAK patients (55.6%) was significantly higher than in adults [32]. This study shows that pediatric TAK combined with CAL was 39.4%. More attention should be paid to CAL in pediatric patients with TAK. In our cohort, children in the CAL group were all subclinical, the common coronary arteries involved were LMCA and RCA, and some patients may have had four coronary arteries involved. CAL is mostly a small or middle coronary artery aneurysm; some children may have giant coronary aneurysmal dilations, thrombosis, and heart failure. Therefore, once a patient is diagnosed with pediatric TAK, the coronary arteries should be evaluated. Adult TAK usually uses coronary CT or angiography, which is better than coronary ultrasound to identify problems of the distal coronary artery, especially stenosis [4.33.34]. However, we found that the CALs of pediatric TAK were different from those of adult patients, the most common of which was coronary artery stenosis. Coronary ultrasound, which is a noninvasive examination that can detect coronary artery dilation, is more suitable for pediatric TAK coronary artery evaluation. Our results also suggest that pediatric TAK treated with regular glucocorticoids, immunosuppressants, or biological agents was well controlled. Most CALs regressed or returned to normal, and no patient suffered from MI. Two deaths in the CAL group were recorded and considered to be related to irregular treatment. After treatment, there was no difference in the survival rates between the CAL and non-CAL groups. Early detection of CAL and prompt corresponding intervention effectively improved the prognosis of pediatric TAK.

The main mechanism of adult TAK involvement in coronary artery stenosis is inflammation of the aorta extending to the opening and near the segment of the coronary artery, leading to intimal hyperplasia, and fibrosis contracture of the middle and outer membranes causes stenosis of the lumen. Previous studies [10] reported that homocysteine, TG, and the TG/HDL-C ratio were independent risk factors for adult TAK complicated with CAL. Ohigashi et al. [35] reported that the incidence of CAD in adult patients with TAK increased with age. In contrast, Shi-Min et al. [36] reported that the age of patients with TAK combined with CAL was mostly<40 years. After multivariate analysis, Wang et al. [11] proposed that age at onset, disease course, height, and body mass index (BMI) were risk factors for adult TAK involving the coronary arteries. In summary, inflammation is not the only mechanism in adult TAK patients with

CAD related to atherosclerosis. The latter is associated with age, glucocorticoid use, and traditional cardiovascular risk factors. However, in our cohort, these children did not have traditional cardiovascular risk factors and did not receive glucocorticoids. The result suggest that pediatric TAK with CAL is associated with inflammation (higher CRP, WBC, PLT, TNF- α and IL-2R levels, lower HGB), which differs from that in adults. In addition, our study showed that the course of disease in the CAL group was shorter than that in the non-CAL group. This observation suggests that CAL tended to have a relatively more rapid clinical course and stronger inflammatory state on admission, including destroyed elastic lamina or muscle media and arterial vasodilation. This may partly explain why CALs quickly resolved in children who received biological agents in combination with traditional immunosuppressive therapy.

In our cohort, age at onset was an independent risk factor for pediatric TAK combined with CAL. This indicates that early disease onset in these patients is more likely to cause CAL, especially at less than 36 months. These findings are similar to those reported by Lu, who presented an unusual case of sudden death in an 8-month infant with TAK [37]. An autopsy revealed that the proximal segment of the left and right coronary arteries showed approximately 60% and over 90% occlusion, respectively. It is suggested that we be alert in recognizing and screening CALs on time and pay close attention to the comprehensive control of inflammation, which is very important in improving the prognosis of TAK in children. In addition, this suggests that TAK and KD should be identified in infants with fever and CALs, which was also Reported by Lee et al. [38]. However, Zhao et al. and Filiz Ekici et al. reported some cases of infant KD complicated by systematic artery aneurysms (SAAs) and CAL [39-41]. This makes it more difficult to distinguish between the two types of systemic vasculitis. Taking our patients into consideration, we believe that the following three points will help distinguish between the two diseases. First, no or weak pulse, hypertension, or blood pressure difference between the upper extremities may exist in pediatric patients with TAK. Second, KD has no reports of diffuse aortitis or arterial stenosis, making it distinguishable from TAK. Third, the responses to treatment were different. Patients with IVIG, ASP, and a short course of glucocorticoids that failed to completely control the inflammation were more likely to be pediatric TAK patients.

Lei et al. [12] reported that TAK children with coronary aneurysmal dilation had more aneurysms or dilation of the aorta and its main branches than those with stenotic lesions only. However, no significant differences were observed in the present cohort. We found that pediatric TAK patients with RAS were less likely to develop CAL. It is well known that RAS, which can cause renal vascula hypertension and decrease renal perfusion, is more com mon in patients with TAK. In severe cases, heart failur and/or renal failure may occur [42]. Renal dysfunctio can activate the renin-angiotensin-aldosterone system cause oxidative stress, and increase the synthesis of endo thelin and inflammatory factors, often combined with variety of risk factors such as old age, obesity, smoking history, hypertension, diabetes, dyslipidemia, and hyper uricemia, which leads to endothelial dysfunction an promotes atherosclerosis [11]. In accordance with the notion, we speculate that adult TAK patients with RA are more likely to have CALs. However, this is contrar to our results on pediatric TAK. The following points an worth considering: 1. There is little correlation betwee CAL and atherosclerosis in pediatric TAK. 2. The characteristic acteristics of blood vessels in children are related. Th arteries in pediatric TAK are in the developmental stag which are thin wall, low elasticity and shorter diameter than adults. It is more prone to dilation than adults. 3. the order of blood vessels affected by vasculitis related t age? Currently, no literature on RAS and CAL has bee retrieved. Therefore, further study is needed to invest gate the mechanism by which pediatric TAK with RA are less likely to develop CALs.

This study was limited by its retrospective design, associated biases, and missing data. The relatively small number of samples collected in our single center might have introduced some bias into the results of the comparisons. Nevertheless, our pediatric cohort represents the largest reported worldwide, and we still conclude with significant findings that can guide our clinical work.

Conclusion

The incidence of pediatric TAK combined with CALs was 39.4%. In the CAL group, 19 (73.1%) cases started within 36 months. None of the patients had symptoms of angina or ischemia on electrocardiogram (ECG), the CALs were detected using coronary ultrasound. The common coronary arteries involved were the LMCA and RCA. CALs are mostly small or middle coronary artery aneurysms, and some children may have giant coronary aneurysmal dilations, thrombosis, and heart failure. This study showed that CAL in pediatric TAK patients has a relatively more rapid clinical course and a stronger inflammatory state at the time of diagnosis. Early onset, especially at less than 36 months, and without RAS is more likely to develop CALs. A thorough assessment of coronary arteries using coronary ultrasound for pediatric TAK without RAS is recommended in the early stage, which is very important in improving the prognosis of pediatric TAK.

	TAK	Takayasu arteritis
ar	CAL	coronary artery lesion
1-	HGB	Hemoglobin
e	CRP	C-reactive proteins
	WBC	white blood cell
n	PLT	Platelet
n,	TNF-α	tumor necrosis factor-alpha
)-	IL-2R	interleukin-2 receptor
a	TG	Triglyceride
	HDL-C	high-density cholesterol
ıg	AESR	average erythrocyte sedimentation rate
r-	FS	Ferritin
d	PRE	Prednisone
is	IL-6 MRA	interleukin-6
	SD	magnetic resonance angiography standard deviation
S	CT	computed tomography
y	NIH	National Institutes of Health
re	LMCA	left main coronary artery
	RCA	right coronary artery
n	LAD	left ascending coronary artery
r-	Cx	circumflex artery
ne	IFX	Infliximab
0	TCZ	Tocilizumab
e,	CTX	Cyclophosphamide
er	Y	Year
Is	ASP	Aspirin
0	р	Patient
	m	Month
n	М	Median
i-	LCA	left coronary artery
S	FIB	Fibrinogen
	CAS	carotid artery stenosis
_	TAS	thoracic aortic stenosis
)-	AAS RAS	abdominal aortic stenosis
1-	CI	renal artery stenosis
<i>v</i> e	SAAs	confidence interval
s.	MRI	systemic artery aneurysms magnetic resonance imaging
	KD	Kawasaki disease
st	IVIG	intravenous immunoglobulin
ì-	MTX	Methotrexate
		memorrane

Supplementary Information

The online version contains supplementary material available at https://doi. org/10.1186/s12969-023-00820-z.

Supplementary Material 1

Acknowledgements

We would like to thank the Imaging Department and Ultrasonic Diagnosis Department of the Children's Hospital Affiliated to the Capital Institute of Pediatrics for their contributions to the diagnosis and treatment of patients in our study.

Authors' contributions

YX wrote the first draft of the manuscript and contributed to the patient management. XL and JL designed and critically revised the manuscript and supervised patient management. LL made many contributions to the data analysis process. GS, JZ, MK, and DZ contributed to patient management. All the authors have read and approved the final version of the manuscript.

Funding

This study was supported by the National Natural Science Foundation of China (81701618) and the Clinical Cultivation Project of the Capital Institute of Pediatrics (Project No.: LCPY-2021-12).

Data availability

All data generated or analyzed during this study are included in this published article.

Declarations

Ethics approval and consent to participation

Parental informed consent for publication was obtained from all participants. This study was approved by the Ethics Committee of Capital Institute of Pediatrics.

Consent for publication

Written informed consent was obtained from the patient's legal guardians for the publication of this case report and any accompanying images.

Competing interests

The authors declare that they have no competing interests.

Received: 11 January 2023 / Accepted: 13 April 2023 Published online: 28 April 2023

References

- Mehrdad Maz SA, Chung A, Abril, et al. 2021 American College of Rheumatology/Vasculitis Foundation Guideline for the management of Giant Cell Arteritis and Takayasu Arteritis. [J] Arthritis Rheumatol. 2021;73(8):1349–65.
- XiaoLiang C, Dai ShengMing, Feng X et al. Takayasu's arteritis: clinical features and outcomes of 125 patients in China. [J] Clin Rheumatol 2010,29(9):973–81.
- Soto ME, Espinola N, Flores-Suarez LF et al. Takayasu arteritis: clinical features in 110 Mexican Mestizo patients and cardiovascular impact on survival and prognosis. [J] Clin Exp Rheumatol 2008,26(3 Suppl 49):S9–15.
- Yuan S-M, Lin H-Z et al. Coronary artery involvements in Takayasu arteritis: systematic review of reports. [J] Gen Thorac Cardiovasc Surg 2020,68(9):883–904.
 Fatos Onen N, Akkoc, et al. Epidemiology of Takayasu arteritis. [J] Presse Med.
- Patos Orierin, Akko, et al. Epidemiology of fakayasu arteritis. [J] Hesse Med. 2017;46(7–8 Pt 2):e197–e203.
 Patol JC. Alter UK Gai, A et al. In Theorem (a actuality and a starting at a s
- Bolek EC, Akca UK, Sari A et al. Is Takayasu's arteritis more severe in children? [J]. Clin Exp Rheumatol, 2021,39 Suppl 129(2):32–8.
- Ryosuke Kowatari M, Minakawa K, Daitoku, et al. Coronary artery bypass for Takayasu's arteritis involving the aortic root in a child. [J] J Card Surg. 2021;36(6):2127–9.
- Tomohiro Iwakura S, Takanashi A, Masuda et al. Coronary ostial angioplasty for juvenile Takayasu arteritis involving the coronary artery using external iliac artery grafts. [J] Gen Thorac Cardiovasc Surg 2022,70(12):1005–8.
- Wilson L, Chandran A, Fudge JC, et al. Takayasu's arteritis presenting as acute myocardial infarction: case series and review of literature. [J] Cardiol Young. 2021;31(11):1866–9.
- 10. Chen S, Luan H, He J et al. The relationships of serum homocysteine levels and traditional lipid indicators with disease activity and coronary artery involvement in Takayasu arteritis. [J] Immunol Res 2020,68(6):405–13.
- 11. Yang Wang ShuJie, Jia Y, Zhou, et al. A study on the risk factors of coronary artery disease in patients with Takayasu arteritis. [J] J Thorac Dis. 2020;12(5):2031–8.
- Chuxiang Lei Y, Huang Su, Yuan, et al. Takayasu Arteritis with coronary artery involvement: differences between Pediatric and adult patients. [J] Can J Cardiol. 2020;36(4):535–42.
- 13. Zhang D, Ming L. Analysis of clinical features of 14 infants with Takayasu arteritis chinese. J Appl Clin Pediatr. 2020;35(1):27–31.
- 14. Zhang D, Ming L. Comparison of clinical features of Takayasu's arteritis in children at different ages. Chin J Appl Clin Pediatr. 2022;37(7):526–9.
- Florence A, Aeschlimann L, Barra R, Alsolaimani et al. Presentation and Disease Course of Childhood-Onset Versus Adult-Onset Takayasu Arteritis. [J] Arthritis Rheumatol 2019,71(2):315–23.
- Debashish Danda R, Goel GJ, et al. Clinical course of 602 patients with Takayasu's arteritis: comparison between childhood-onset versus adult onset disease. [J] Rheumatol (Oxford). 2021;60(5):2246–55.
- 17. Misra DP, Rathore U, Kopp CR et al. Presentation and clinical course of pediatric-onset versus adult-onset Takayasu arteritis-a systematic review and meta-analysis. [J] Clin Rheumatol 2022,41(12):3601–13.
- 18. Seza Ozen A, Pistorio, Silvia M, Iusan et al. EULAR/PRINTO/PRES criteria for Henoch-Schönlein purpura, childhood polyarteritis nodosa, childhood

Wegener granulomatosis and childhood Takayasu arteritis: Ankara 2008. Part II: Final classification criteria. [J] Ann Rheum Dis 2010,69(5):798–806.

- Brian W, McCrindle AH, Rowley JW, Newburger et al. Diagnosis, Treatment, and Long-Term Management of Kawasaki Disease: A Scientific Statement for Health Professionals From the American Heart Association. [J] Circulation 2017,135(17):e927–99.
- Grotenhuis HB, Aeschlimann FA, Hui W, et al. Increased arterial stiffness adversely affects left ventricular mechanics in patients with Pediatric Takayasu Arteritis from a Toronto Cohort. J Clin Rheumatol. 2019;25(4):171–5.
- Nerenberg KA, Zarnke KB, Leung AA, et al. Hypertension Canada's 2018 guidelines for diagnosis, Risk Assessment, Prevention, and treatment of hypertension in adults and children. Can J Cardiol. 2018;34:506–25.
- 22. Joint Committee for Guideline R. 2018 Chinese Guidelines for Prevention and Treatment of Hypertension-A report of the Revision Committee of Chinese. Guidelines for Prevention and Treatment of Hypertension. J Geriatr Cardiol. 2019;16:182–241.
- Sun T, Zhang H, Ma W, et al. Coronary artery involvement in takayasu arteritis in 45 chinese patients. [J] J Rheumatol. 2013;40(4):493–7.
- Shiqiang Zhou C, Gao F, Li, et al. Acute myocardial infarction with left main coronary artery ostial negative remodelling as the first manifestation of Takayasu arteritis: a case report. [J] BMC Cardiovasc Disord. 2021;21(1):560.
- Sana Ouali S, Kacem FB, Fradj, et al. Takayasu arteritis with coronary aneurysms causing acute myocardial infarction in a young man. [J] Tex Heart Inst J. 2011;38(2):183–6.
- 26. Wang L, Ma T, Zhao Y-T et al. Takayasu arteritis masquerading as stable angina in a 29-year-old man. [J]. Am J Emerg Med,2017,35(4):663.e3-663.e4.
- 27. Rav-Acha M, Plot L, Peled N, Amital H. Coronary involvement in Takayasu's arteritis. Autoimmun Rev. 2007;6(8):566–71.
- Weiping Ci Y, Zhao T, Bi, et al. Male patients with Takayasu Arteritis and Coronary Artery involvement are Prone to have serious coronary stenosis and high mortality. [J] Curr Vasc Pharmacol. 2022;20(1):62–8.
- 29. Mathew AJ, Goel R, Kumar S, Danda D. Childhood-onset Takayasu arteritis: an update. Int J Rheum Dis. 2016;19(2):116–26.
- 30. Endo M, Tomizawa Y, Nishida H, et al. Angiographic findings and surgical treatments of coronary artery involvement in Takayasu arteritis. J Thorac Cardiovasc Surg. 2003;125(3):570–7.
- Rav-Acha M, Plot L, Peled N, Amital H. Coronary involvement in Takayasu's arteritis. Autoimmun Rev. 2007;6(8):566–71.
- 32. Shaun Mohan S, Poff, Kathryn S, Torok, et al. Coronary artery involvement in pediatric Takayasu's arteritis: case report and literature review. [J] Pediatr Rheumatol Online J. 2013;11(1):4.
- Yang L, Zhang H, Jiang X et al. Clinical manifestations and longterm outcome for patients with Takayasu arteritis in China[J]. J Rheumatol 2014;41(12):2439–46.
- Huang Z, Zhang H, Wang M, et al. Revascularization Versus Medical Therapy in Takayasu's Arteritis patients with coronary artery involvement. [J] Rheumatol Ther. 2021;8(1):119–33.
- Hirokazu Ohigashi G, Haraguchi M, Konishi et al. Improved prognosis of Takayasu arteritis over the past decade–comprehensive analysis of 106 patients. [J] Circ J 2012,76(4):1004–11.
- Roman Pavić R, Blažeković D, Divković et al. Aggressive progression of Takayasu's arteritis in infancy: a case report. [J] Acta Clin Croat 2019,58(3):535–9.
- Wang EL, Sato Y, Takeichi T, et al. Sudden death of an infant with coronary involvement due to Takayasu arteritis. [J] Cardiovasc Pathol. 2013;22(1):109–11.
- Lee M, Meidan E, Son MaryBeth, et al. Coronary artery aneurysms in children is not always Kawasaki disease: a case report on Takayasu arteritis. [J] BMC Rheumatol. 2021;5(1):27.
- Zhao Q-M, Liang X-C, Wu L, et al. Neonatal Kawasaki disease with multiple arterial aneurysms: a case report. [J] Pediatr Rheumatol Online J. 2020;18(1):50.
- Filiz Ekici B, Varan A, Kocabaş et al. Multiple giant aneurysms and stenoses of the coronary and systemic arteries in an infant with kawasaki disease at the early stage of convalescent period. [J] Echocardiography 2014,31(5):E147–50.
- QuMing Zhao C, Chu L, Wu et al. Systemic Artery Aneurysms and Kawasaki Disease. [J].Pediatrics,2019,144(6).
- Santo MD, Stelmaszewski EV, Villa A, et al. Takayasu arteritis in paediatrics. [J] Cardiol Young. 2018;28(3):354–61.

Publisher's Note

Springer Nature remains neutral with regard to jurisdictional claims in published maps and institutional affiliations.