

PUBLISHER CORRECTION

Open Access



Publisher Correction: Musculoskeletal involvement in childhood leukemia: Characteristics and survival outcomes

Sirinthip Kittivisuit¹, Pornpun Sripornsawan¹, Natsaruth Songthawee¹, Shevachut Chavananon¹, Edward B. McNeil² and Thirachit Chotsampancharoen^{1*}

Correction to: *Pediatr Rheumatol* 20, 34 (2022)
<https://doi.org/10.1186/s12969-022-00692-9>

The original publication of this article [1] contained reference to Figs. 1 and 2, but these figures were not included in the article due to an error in the publication process.

The figures are shown in this correction article, the original article has been updated.

The publisher apologizes to the readers & authors for the inconvenience caused.

Author details

¹Department of Pediatrics, Faculty of Medicine, Prince of Songkla University, Hat Yai, Thailand. ²Epidemiology Unit, Faculty of Medicine, Prince of Songkla University, Hat Yai, Thailand.

Published online: 23 May 2022

The original article can be found online at <https://doi.org/10.1186/s12969-022-00692-9>.

*Correspondence: cthachit@yahoo.com; cteerach@medicine.psu.ac.th

¹ Department of Pediatrics, Faculty of Medicine, Prince of Songkla University, Hat Yai, Thailand

Full list of author information is available at the end of the article

Reference

1. Kittivisuit S, Sripornsawan P, Songthawee N, Chavananon S, McNeil EB, Chotsampancharoen T. Musculoskeletal involvement in childhood leukemia: Characteristics and survival outcomes. *Pediatr Rheumatol*. 2022;20:34.

Publisher's Note

Springer Nature remains neutral with regard to jurisdictional claims in published maps and institutional affiliations.



© The Author(s) 2022. **Open Access** This article is licensed under a Creative Commons Attribution 4.0 International License, which permits use, sharing, adaptation, distribution and reproduction in any medium or format, as long as you give appropriate credit to the original author(s) and the source, provide a link to the Creative Commons licence, and indicate if changes were made. The images or other third party material in this article are included in the article's Creative Commons licence, unless indicated otherwise in a credit line to the material. If material is not included in the article's Creative Commons licence and your intended use is not permitted by statutory regulation or exceeds the permitted use, you will need to obtain permission directly from the copyright holder. To view a copy of this licence, visit <http://creativecommons.org/licenses/by/4.0/>. The Creative Commons Public Domain Dedication waiver (<http://creativecommons.org/publicdomain/zero/1.0/>) applies to the data made available in this article, unless otherwise stated in a credit line to the data.



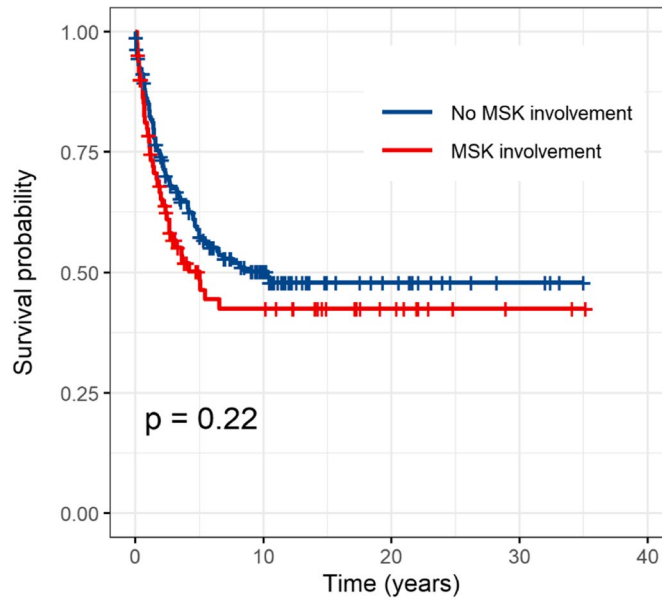

Number at risk

No MSK involvement	162	47	14	4	0
MSK involvement	81	22	9	2	0

Fig. 1 Comparison of overall survival by musculoskeletal involvement among the 243 propensity-score matched study patients



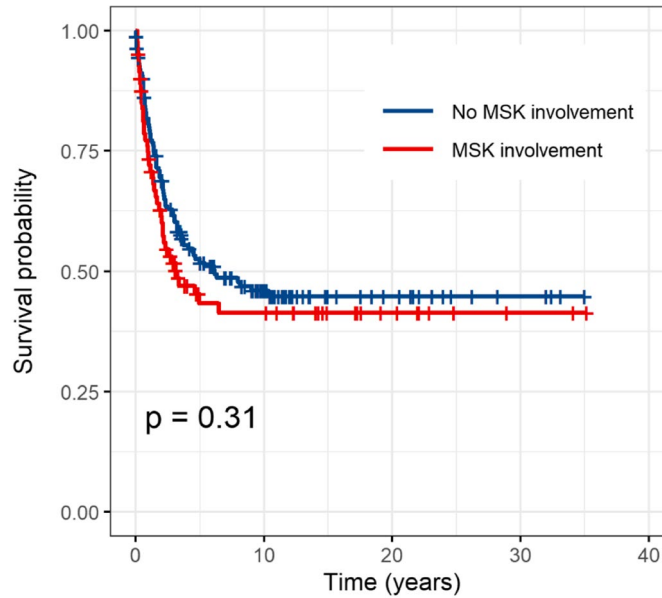

Number at risk

No MSK involvement	162	43	13	4	0
MSK involvement	81	21	8	2	0

Fig. 2 Comparison of event free survival by musculoskeletal involvement among the 243 propensity-score matched patients